

AL-AZHAR Assiut Dental Journal

The Official Publication of The Faculty of Dental Medicine, Al-Azhar Assiut University, Egypt

AADJ, Vol. 5, No. 2, October (2022) — PP. 157:169 ISSD 2682-2822

Evaluation of Different Histologic Reactions in Dentin-Pulp Organs after Stimulation with Laser, MTA, and TheraCal as Pulp Capping Therapies

Ehab Hammed Mustafa Elwardany^{*1}, Hany Abdelhamid Sherif ², Mohamed Mounir Ali ², Hany Mahmoud Mahmoud ², Alaa eldeen Abdallah³

Codex : 03/2022/10

Aadj@azhar.edu.eg

KEYWORDS

Dentin-Pulp Organ, Histologic Reactions, Laser, MTA, TheraCal

- Department of Oral and Dental Biology, Faculty of Dental Medicine, Al-Azhar University, Assiut, Egypt.
- Department of Oral and Dental Biology, Faculty of Dental Medicine, Al-Azhar University, Cairo (Boys), Egypt.
- Department of Pediatric Dentistry and Dental Public Health, Faculty of Dental Medicine, Al-Azhar University, Cairo (Boys), Egypt.
- * Corresponding Author e-mail: drehab.elwardany @azhar.edu.eg

ABSTRACT

Aims: to assess the different histologic reactions in dentin-pulp organs in the pulp of mongrel dogs after stimulation with Low-Level Laser (LLL), mineral trioxide aggregate (MTA), and TheraCal light-cured (LC) as capping therapies and compare it with the conventional calcium hydroxide (Ca(OH)) cement material. Subjects and Methods: Eight male mongrel dogs weighing 10-15 kg and 12-18 months old were chosen for this study. The pulp exposure was done via the preparation of a class V cavity on the buccal surface of the premolar teeth. In each doge, the premolar teeth were involved and assigned to four different groups based on the treatment procedure (group 1: LLL; group 2: MTA; group 3: TheraCal LC; and group 4; Ca(OH). The histological reactions at the site of exposure and the mid-region (including odontogenic zones, pulp cores, and supposed tertiary dentin formation) were recorded at 3 different follow-up periods (7, 14, and 42 days). Results: The histological finding showed different histological reactions in the dentin-pulp organs at the site of exposure and the mid-region in response to the different capping materials at different follow-up periods with a higher positive effect with Laser, and MTA followed by TheraCal LC, and Ca(OH) at different follow-up periods.Conclusion: The use of Laser, and MTA as pulp-capping therapies has a considerable positive histological reaction on the dentin-Pulp organs when compared with TheraCal and Ca(OH).

INTRODUCTION

The standard basis of restorative dentistry relay on the conservation of the dentin-pulp complex in a healthy state with proper function which results in the successful healing of injured dental pulp. ⁽¹⁾ The physiognomies of proper healing of exposed dental pulp comprise restructuring of the injured pulp tissues, differentiation of newly odontoblastic-like cells (ODLCs) from the sub-odontoblastic cells, and consequently healing of the dentin tissues via formation of what is called "reparative dentin". ^(2,3) 158

The procedure of covering the exposed pulp tissues with capping material is known as "direct pulp capping (or) vital pulp therapy" and implicates the placement of a biocompatible material on the pulpal tissue exposed to accidental traumatic injury.^(4,5) The goals of this therapeutic expanse are to preserve the pulp health through capping and protecting the pulp against the penetration of bacteria, support the pulpal organ to divide at the exposure site and initiate the formation of a dentin-like bridge. ^(6,7)

The use of Ca (OH) as a direct pulp capping material during vital pulp therapy is a classic method, however, using Ca (OH) has numerous shortcomings, comprising its excessive initial solubility and arbitrary treatment sequels. ⁽⁸⁻¹⁰⁾ Therefore, a diversity of newly introduced pulp capping materials has been proposed as alternatives; one such alternative material is MTA. ⁽¹¹⁾ In this regard, MTA has been documented as a biocompatible material that induces exceptional induction for the formation of hard dental tissue. ^(12,13) Primarily, MTA was used in endodontics treatment to close off entirely the communication passageways between the canal system space and the exterior tooth surface. ⁽¹⁴⁾

TheraCal LC is another capping material for the exposed pulp in the case of vital pulp therapy.⁽¹⁵⁾ TheraCal is a filled calcium-silicate-based liner modified with light-cured resin that is proposed in the dental market for use in diverse vital pulp therapies. It was stated that TheraCal LC was introduced as a low cytotoxic light-cured resin liner. (15,16) Moreover, TheraCal LC has been stated to have inferior solubility, excluding alkaline pH, and superior Ca release when compared with the conventional MTA or traditional Ca (OH). ^(15,17) Moreover, in an earlier Vivo study, TheraCal LC has hard tissue formation that has been described to be equivalent to pure Portland cement and better than the conventional Ca (OH) or glass ionomer cement (GIC) without a significant inflammation for the pulpal tissues. (18)

LLL, when used in cells or tissues, is not grounded on the process of heating, i.e. "the absorbed photons energies not altered into heat", but transformed into photophysical, photochemical, and/or photobiological consequences. ^(19,20) It was stated that when laser light in a suitable dosage interacts with tissue or cells their functions can be motivated. ⁽²¹⁾ Therefore, nowadays LLLT has been used as a biosstimulator for tissue healing, as it helps to enhance cell proliferation, local circulation, and synthesis of collagen. ⁽¹⁹⁻²¹⁾

However, the histologic reaction of the pulpal organ in response to the LLL capping therapy, and capping materials has not been established. Therefore, this current study was directed to assess the healing progress of the dentin-pulp organ in response to various treatment modalities of LLL, MTA, and TheraCal LC in dog pulpotomy models in terms of histologic reactions and immuno-histochemical responses and compare it with Ca(OH) as the gold standard pulp capping material.

MATERIALS AND METHODS

Animal selection and operative procedures:

Eight male mongrel dogs weighing 10-15 kg and 12-18 months old were chosen for this study. The animals had intact dentition and a healthful periodontium. Animal selection, administration, surgical protocol, and provision were implemented according to routine measures approved by the Faculty of Veterinary, Cairo University. Dogs were exposed to free admission to diet and water.

All operative procedures were achieved under general anesthesia in a sterile operating room under aseptic circumstances with limited isolation. The animals were injected intravascularly by tramadol (1 mg/kg) and intramuscularly by xylazine (0.2 mg/kg) and zoletil (5 mg/kg). Subcutaneous injection of enrofloxacin (5 mg/kg) was given before and after treatment and intraoral amoxicillin-clavulanate (12.5 mg/kg) was given for 5 to 7 days postoperatively to counteract infection. ⁽²²⁾



Cavity preparation

The surgical field was disinfected with 0.2% chlorhexidine gluconate and a dry field was attained readily using cotton rolls and gauze.⁽²³⁾ Buccal Class V cavities were prepared on the cervical third of the buccal surface of each tooth roughly (0.5-1 mm)coronal to the gingival margin. To confirm proper cutting efficacy, a new bur was used on each quadrant. ⁽²⁴⁾ The deepness of the cavity preparation is assorted rendering to the anatomy of each tooth using a sterile round bur # 2 under cooling with sterile normal saline solution. Pulp exposure was achieved in the middle of the cavity floor. After these procedures, the cavity was irrigated and the dentin debris was removed by the use of 10ml of sterile saline solution. Finally, hemostasis was attained by employing a cotton pellet over the exposure sites for 10 seconds.⁽²⁵⁾ (Figure 1)

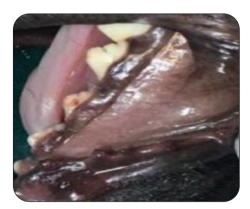

Fig. (1) Dog teeth just after coronal pulp exposure.

Sample grouping and restoration:

In each doge four premolar teeth were involved and allocated to four different groups based on the treatment method group 1: Laser; group 2: MTA; group 3; TheraCal LC, and group 4; Ca (OH).

In group 1; the soft laser used was an aluminum gallium diode laser arsenide (Pocket Laser, Orotig. Med, S.r.I, Italy) with energy source of 660-nm and power of 3-mW and 18 J/cm². The light was applied at a 0.5-1 cm distance from the tooth surface. LLLT was standardized at 4-second exposures per

159

point; buccal, palatal, and perpendicular to the tooth axis then calcium hydroxide was placed on exposure site.⁽²⁶⁾ In group 2; ProRoot MTA (Dentsply, Tulsa, OK) powder was mixed with water (3:1) on a glass slab by using a metal spatula according to manufacture instructions and then applied immediately to the exposure area. (11) In group 3; TheraCal LC (Bisco Inc, Schaumburg, IL, USA) paste in a pre-mixed syringe, was applied from the dispensing tips directly to the dried exposure area in thickness of 1-mm and extended 1-mm beyond the exposure onto sound dentin, and then light-cured for 20 seconds. ⁽¹⁶⁾ In group 4; A two-paste system Ca (OH) (Dentsply Caulk, Milford, USA, LOT 023407) was mixed following manufacturer instructions on a paper pad with plastic spatulas and applied to the exposure site using a Dycal carrier. (8) For all cavities in all groups the GIC (Fuji IX GP) was used as a final coronal restoration.

Samples preparation for histological examination:

The dogs were sacrificed at 7, 14, and 42 days after the end of the operative procedures. The samples were fixed in 10% formalin for 2 weeks then the samples were decalcified using ethylene diaminetetra-acetic acid (EDTA) in a concentration of 125 gm in one liter of distilled water and sodium hydroxide structures as a buffer for 2 weeks. Then, the samples were washed with running water to remove any decalcifying leftovers. After that sample dehydration was performed in ascending grades of ethyl alcohol starting by 70% till 100% and methyl benzoate for 1 day. To remove the alcohol residue, paraffin benzol was used for 2 hours. Samples were then immersed in paraffin wax "in three changes" and then consigned in wax blocks of the appropriate size to be disposed of for cutting. Cutting of the tissue samples was done using microtome for serial sections of 4-6 um thick. (25)

Histological examination:

After sample preparation, the staining was done with regular Hematoxylin and Eosin as well as

Evaluation of Different Histologic Reactions in Dentin-Pulp Organs after Stimulation with Laser, MTA, and TheraCal as Pulp Capping Therapies

160

Masson trichrome stains to assess diverse histologic reactions in dentin-pulp organs involving odontogenic zones, pulp cores, and supposed tertiary dentin formation. Masson trichrome stained collagen fibers in dentin-pulp organ discharged by fibroblasts, odontoblasts, and ODLCs. Mature collagen fibers were stained with green color and immature fibers with red color. ⁽²⁷⁾

RESULTS

Histologic changes result after 7 days:

At the exposure site, the histologic pulp changes showed comprehensive damage and atrophy to the odontogenic layer (ODL), in some areas vacuolization of odontoblasts was evinced for the four tested pulp therapies. While some residues of capping material were existing for MTA and TheraCal only. However, Laser and MTA pulp therapies showed granulation tissue formation with multiple macrophages, fibroblasts, and newly proliferated blood vessels were formed. Also, in the MTA group, undifferentiated mesenchymal cells (UMS) appeared with high mitotic activity was noticed. While for TheraCal and Ca(OH), the pulp tissues showed liquefaction necrosis with some areas of clotted blood, and Inflammatory cell infiltrations. The blood vessels were dilated and clotted in response to all materials, and MTA and Ca(OH) showed distended red blood cells (RBCs). (**Figure 2**)

The mid-region of the pulp tissues showed complete degeneration of the odontoblastic layer in some areas in all tested pulp therapies. Laser, MTA, and Ca(OH) pulp therapies showed granulation tissue formed of (multiple macrophages, fibroblasts, and newly formed blood capillaries) which replace the odontogenic zone. While TheraCal showed the disappearance of the cell-free zone (CFZ). In all tested pulp therapies, the cell-rich zone (CRZ) showed increased activity through multiple mitotic figures and migration of UDMCs toward the dentinal wall. The rest of the pulp demonstrated Inflammatory cell infiltrations, and dilated arterioles engorged with RBCs. A newly proliferated blood capillaries were formed in response to MTA and Ca(OH). In the pulp core, fibroblasts showed a high mitotic activity index and scattered in collagen fiber meshwork in TheraCal and MTA. However, in Laser and MTA, the fibrs appeared densely packed together with areas of calcification stained by Masson trichrome. In Ca(OH), the fibroblasts showed high mitotic activity, the periphery showed the disappearance of the ODL which was completely replaced by granulation tissue. (Figure 3)

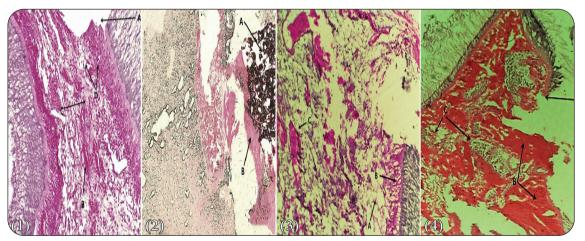

Fig. (2) (1) Laser; (A) complete degeneration of odontogenic zone, (B) dilated blood vessels, (C)granulation tissue and (D) proliferating blood capillaries. H&E stain (20x); (2) MTA; (A) remnant of capping material and (B) blood clot. H&E stain (20x); (3) TheraCal; (A) liquefaction necrosis, (B) odontoblasts vacuolization, and (C) dilated, clotted blood vessels. H&E stain (20x); (4) Ca(OH); (A) complete degeneration of odontogenic zone, (B) blood clot and (C) necrosis. H&E stain (20x)



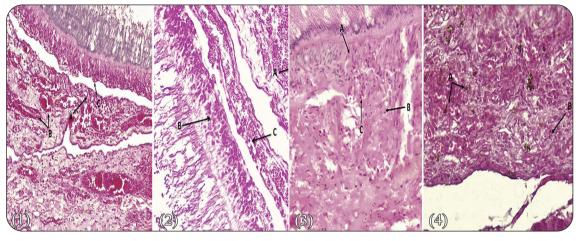

Fig. (3) (1) Laser; (A) granulation tissue, (B) dilated blood vessels, and (C) mitotic figures. H&E stain (20x); (2) MTA; (A) inflammatory cell infiltrate, (B) multiple mitotic figures, and (C) multiple macrophages. H&E stain (40x); (3) TheraCal; (A) multiple mitotic figures, (B) dilated blood vessels, (C) newly proliferated blood capillaries and (D) inflammatory cell infiltrates. H&E stain (40x); (4) Ca(OH) (A) complete degeneration of odontogenic layer, (B) granulation tissue and (C) inflammatory cell infiltrate. H&E stain (40x)

Histologic changes result after 14 days:

At the exposure site, the histologic pulp changes followed the laser therapy showed disappearance of odontogenic layer, formation of organized granulation tissue closing exposure site, some specimens showed partial hard tissue formation at the site of exposure, newly formed predentin on each side of the pulp, formation of collagen bundles closely packed to each other, areas of calcification. Masson trichrome stain showed the red color of a partially calcified bridge. Some specimens showed moderate inflammatory cells infiltrate and edema. While in the MTA group showed black areas representing the capping material surrounded by a thin area of hard tissue calcification closing exposure site, collagen fiber bundles (CFBs) closely packed to each other, and mild inflammatory cell infiltrations. The response of the pulp tissues to MTA capping material showed very high mitotic figures of fibroblasts and UMC, and migration of UDMCs to form ODLCs. Multiple proliferating blood capillaries (PBC) and red-colored calcific tissue formation surrounding capping material stained by Masson trichrome were observed. TheraCal group showed granulation tissue formation beneath parts of capping material, degeneration of ODL, CFBs were closely packed to each other, and inflammatory cell infiltrations. High

mitotic index of fibroblasts and UDMCs, many PBC, and no signs of hard tissue formation. Ca(OH) group showed degeneration and complete loss of ODL and formation of granulation tissue at exposure site, CFBs closely packed to each other, and moderate inflammatory cell infiltrations. Multiple dilated blood vessels engorged with RBCs were observed, and odontoblasts in some areas appeared vacuolated, with no signs of hard tissue formation. (**Figure 4**)

In the mid-region, the examined pulp tissue of this period showed that; in the Laser and MTA groups the ODLCs were prearranged alongside the dentin and intermingled with PBC. Additionally, the CFZ disappeared, and CRZ appeared full of mitotic divisions of UDMCs in the Laser and MTA group. Also, there were multiple dilated blood vessels engorged with RBCs, CFBs appeared closely packed to each other, and some specimens show intense edema. In the TheraCal group; the ODL completely disappeared and was replaced by organized granulation tissue, fibroblasts showing high mitotic activity, and the rest of the pulp demonstrated inflammatory cell infiltrations and dilated blood vessels engorged with RBCs. Some specimens show edema. In the Ca (OH) group; the ODL appeared vacuolated, and numerous PBC was formed.

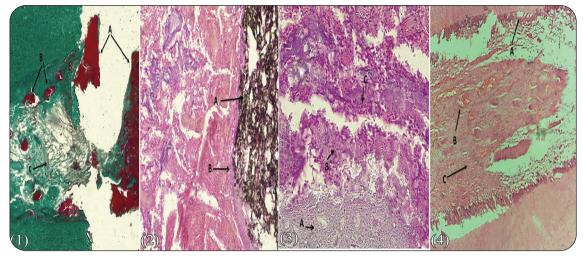

Fig. (4) (1) Laser; (A) red color partial calcified bridge, (B) areas of calcification, and (C) collagen bundles. Masson trichrome stain (20x); (2) MTA; (A) capping material (B) hard tissue calcification. H&E stain (40x); (3) TheraCal; (A) capping material, (C) granulation tissue, and (D) mitotic division of fibroblasts. H&E stain (20x); (4) Ca(OH); (A) vacuolated odontoblasts, (B) dilated blood vessels, and (C) collagen bundles. H&E stain (20x)

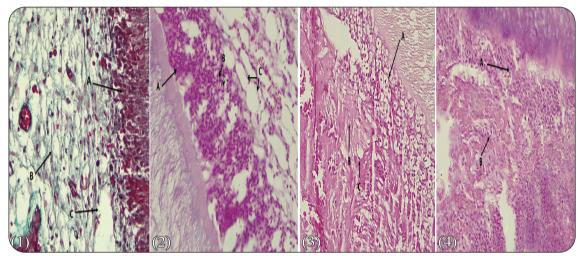

Fig. (5) (1) Laser; (A) odontoblast like cells, (B) normal pulp architecture and (C) edema. Masson trichrome stain (40x); (2) MTA;
(A) OBLCs (B) mitotic divisions of UMCs and (C) edema. H&E stain (40x); (3) TheraCal; (A) organized granulation tissue
(B) mitotic division of fibroblasts. H&E stain (40x); (4) Ca(OH); (A) vacuolated odontoblasts (B) collagen fiber and (C) proliferating blood capillaries. H&E stain (40x)

In some areas; several mitotic divisions of UDMCs were present. Additionally, there were multiple dilated blood vessels engorged with RBCs, and CFBs appeared closely packed with each other. (Figure 5)

Histologic changes result after 42 days:

At the exposure site, the all examined samples showed that; the ODL disintegrated, atrophied, or disappeared. In the MTA groups, most of the examined specimens showed complete dentin bridge configuration closing exposure site while in Laser specimens most specimens showed incomplete dentin bridge formation. Both of MTA and Laser specimens showed a slight inflammatory reaction. While, in the TheraCal group, the examined pulp tissue at the site of exposure in some areas showed restored normal architecture, and formation of partial and thin fibrous tissue at the exposure site while in some specimen's granulation tissue closing exposure site. Some specimens showed areas of calcification and



inter-cellular edema, but no signs of hard tissue formation. However, the samples of the Ca(OH) group, showed that the exposure site was closed by organized granulation and fibrous tissues. areas of liquefaction necrosis were present, there were a little number of extravasated blood vessels under the fibrous tissues. (**Figure 6**)

In the mid-region, the examined pulp tissue for the Laser and MTA groups showed that; the odontogenic zone in some specimens return to a normal pseudostratified appearance and normal radicular pulp tissues without inflammatory cell infiltrations in some specimens. Numerous newly formed blood capillaries appear in the odontogenic zone. The blood vessels appeared less dilated and also engorged with RBCs, pulp core appeared with more or less normal architecture, multiple blood vessels, fibroblasts, and fibers. While TheraCal showed loss of odontogenic layer, there were ODLCs with numerous newly formed blood capillaries, organized granulation tissue showed increased activity through multiple mitotic figures, and migration of UDMCs toward the dentinal wall to form ODLCs. Some specimens showed vacuolated odontoblasts, the blood vessels still dilated and engorged with RBCs, and organized granulation tissue still present in the pulp mid-region. The pulp core appeared more or less close to normal architecture. However, Ca(OH) showed that; the odontogenic layer appeared degenerated, vacuolated and ghost-like cells, underneath there, was granulation tissue formation with multiple fibroblasts and fibers. Area of calcification and edema were noticed, and the blood vessels were still dilated and engorged with RBCs in this group. (Figure 7)



Fig. (6) (1) Laser; (A) complete dentin bridge and (B) area of calcification. Masson trichrome stain (20x); (2) MTA; (A) capping material, (B) hard tissue bridge. Masson trichrome stain (20x); (3) TheraCal; (A) no signs of hard tissue formation, (B) area of calcification. Masson trichrome stain (20x); (4) Ca-OH (A) fibrous tissues. Masson trichrome stain (20x)

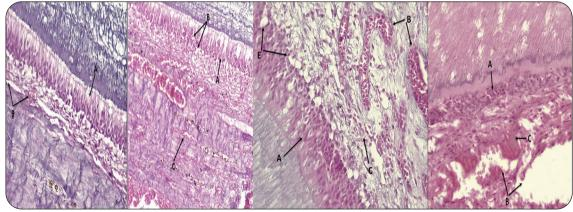

Fig. (7) (1) Laser; (A) odontoblasts with normal pseudostratified appearance (B) proliferating blood capillaries. H&E stain (40x);
(2) MTA; (A) normal odontoblastic layer, (B) newly formed blood capillaries, and (C) less dilated blood vessels engorged with RBCs. H&E stain (40x); (3) TheraCal; (A) close to normal odontoblastic layer, (B) dilated blood vessels engorged with RBCs, (C) inflammatory cell infiltrate, and (E) newly formed blood capillaries. H&E stain (20x); (4) Ca(OH); (A) degenerated odontoblasts, (B) edema and (C) area of calcification. H&E stain (40x)

DISCUSSION

Preserving dental pulp vitality has been one of the primary goals of dental caries management for a long time. If the pulp chamber was accidentally exposed, it is preserved typically by the procedure of direct capping or pulpotomy that depends on the capability of the dentin-pulp complex to repair and form a new dentin layer. ⁽²⁸⁾

The tooth pulp is a highly vascular connective tissue. Normally, pulp cells can differ into protective and formative cells. The protective cells include lymphocytes, macrophages, and mast cells while the formative cells are UDMCs, fibroblasts, pericytes, and odontoblasts. The odontoblasts are accountable for the process of dentinogenesis, they are post-mitotic cells "i.e. once differentiated they can no longer divide and can only be replaced from the sub-odontoblastic cells layer". The fibroblasts are the commonest cells in dental pulp, they are accountable for discharging collagen and ground-like substances. ⁽²⁹⁾

In dental pulp, the process of cell repair commences later to the control of the inflammation, with the substitute of the damaged or necrotic region by the UDMCs. After differentiation, these mesenchymal cells resulted in tissues alike the earlier undamaged cells. There are three consecutive stages of cell regeneration: slight inflammation supplementary with cell enlistment, and cell multiplying to fill the injury site, followed by cell differentiation to generate de-novo odontoblasts for the creation of reparative dentin. ⁽³⁰⁾

A dog model was chosen for this study because this was the most widely used experimental model in biological research. Additionally, it has been stated that the pulpal, apical, and periapical recovery course in dogs resembles that in humans. ⁽²²⁾ Furthermore, the dogs' teeth are sufficiently large to enable the steps of cavity planning and to allow sufficient room required for placing the capping materials with good screen-ability and accessibility. ⁽³¹⁾ In the current study, MTA, TheraCal LC, and Ca(OH) were selected as tested materials because they could perform as a scaffold for the formation of reparative dentin. Because the dentinal fluids can engross within it, causing the discharge of Ca and hydroxyl ions (OH), the tooth responds positively to them to form apatite which plays a critical role in pulpal protection. ⁽³²⁾

In the current study, the exposure site was chosen to study the histologic changes because, at this site the vascular endothelial injury consequences in the stimulation of the complement cascade, platelet accumulation, and liberation of its granular contents. This platelet degranulation liberates growth factors (GF) and elicits chemotactic signals. Then polymorphonuclear leukocytes (PMNs), tissue macrophages, lymphocytes, and blood monocytes, are drawn toward the injury site and are triggered to liberate cytokines that can excite angiogenesis.⁽³³⁾ The granulation tissue comprises a huge number of inflammatory cells, fibroblasts, degenerated cells, proliferating BVs, and necrotic materials as a standard response to surgical processes. In addition, in the course of wound repair, obvious inflammatory cell infiltration occurred and macrophages overwhelmed necrotic materials. Increasing the phagocytic activity of macrophages during the process of tissue repair, facilitating the wound cleaning, and ascertaining the circumstances required for the succeeding proliferative phase.⁽²¹⁾

The histological results of the Laser and MTA groups at 7 days' intervals showed granulation tissue formation with multiple macrophages, Russel bodies, and fibroblasts in addition to the formation of newly proliferated blood vessels, and the existence of mild inflammatory cell infiltrates. This is because MTA is less toxic, causes less pulpal inflammation, and can direct the progenitor cells' migration toward the material-pulp interface and stimulates their differentiation to odontoblastic cells secreting reparative dentin. ⁽³⁴⁾ Additionally, it was stated that LLL therapy improves the chemotactic and phagocytic activities of human leukocytes. In the process



of wound repair, activation of lymphocytes by laser radiation can make them more responsive to stimulatory mediators present in injured tissues.⁽³⁵⁾

In the mid-portion of the pulp specimens treated with Laser and MTA after 7 days, the CRZ in some areas showed increased activity through multiple mitotic figures and migration of UDMCs toward the dentinal wall, the rest of the pulp demonstrated mild inflammatory cell infiltrates. These findings also coordinated with D'Arcangelo et al, ⁽³⁶⁾ who stated that the use of MTA, as a capping material, resulted in infrequent inflammatory cells, and increased the proliferative activity of the odontoblasts after 7 days. Also, it was stated that therapeutic-laser treatment increases the phagocytic activity of macrophages during the tissue repair, facilitating cleaning of the wound and establishing the conditions needed for the subsequent proliferative phase. ⁽³⁵⁾

However, the histological results of the TheraCal and Ca(OH) groups at 7 days' intervals showed liquefaction necrosis with some areas of clotted blood, and high inflammatory cell infiltrate, in the pulp core fibroblasts showed high mitotic index and scattered in collagen fiber meshwork. These results come in agreement with Lee (37) who stated that TheraCal specimens had a high extensive inflammation percentage, dilated blood vessels, and disintegration in the superficial cell layers and these changes may be because TheraCal contains resinous components such as hydroxyethyl methacrylate, bisphenol A-glycidyl methacrylate (Bis-GMA), and urethane di-methacrylate (UDMA) monomers. If TheraCal is un-polymerized, the free monomers can be dispersed through the dentinal tubules and reach the underlying pulpal tissues where they can employ their poisonous upshots. Also, Pereira et al, (38) and Oguntebi et al, (39) stated that the preliminary effect of Ca(OH) on the pulp is destructive, and caused chemical grievance by hydroxyl ions (OH)⁺ due to its high initial alkalinity that commanding superficial necrosis of the pulp with mild irritation with the existence of moderate to the severe cellular inflammatory response.

The histological results of the Laser and MTA groups at 14 days' intervals in the exposure site showed hard tissue calcification closing the exposure site, mild inflammatory cell infiltrates, very high mitotic figures of fibroblasts, and migration of UDMCs to form odontoblast-like cells. These results agreed with Chicarelli et al, (40) and Parolia et al, ⁽⁴¹⁾ who suggest that The MTA groups showed induction of amorphous mineralized material in the middle of cellular tissue and scattered scanty inflammatory cells. Moreover, many authors (35,42) confirmed that LLL therapy stimulates endothelial cell proliferation, hence the formation of frequent blood vessels, and also excites the local microcirculation in combination with the relaxation of vascular smooth muscle, thus paying to the anti-inflammatory and analgesic effects of laser therapy. Other authors have assumed that the angiogenesis process is of prime importance for the renewal of the dentinpulp complex. (30) Furthermore, it was affirmed that endothelial cells are essential for elaborate dentin and that progenitor cells migrate from the pulp in reply to endothelial cell injury. (43)

The histological results of the TheraCal and Ca(OH) groups at 14 days' intervals showed granulation tissue formation beneath parts of capping material, with no signs of hard tissue formation. These results agreed with Andrei et al, ⁽⁴⁴⁾ who proved that the TheraCal LC specimens lacked the deposition of hard tissue, most likely due to pulp necrosis. These results also come in agreement with Oguntebi et al, ⁽³⁹⁾ who reported moderate to a severe cellular inflammatory response to Ca(OH) due to its initial high alkalinity.

The histological results of the Laser and MTA groups at 42 days' intervals in the exposure site showed partial to complete dentin bridge formation closing the exposure site, a slight inflammatory reaction. The present findings coordinated with Dammaschke et al, ⁽³⁴⁾ and Lee et al, ⁽³⁷⁾ who evident formation of newly mineralized tissue in the area of investigational exposure to a varying extent with nearly free of inflammation. Also, the results of

Evaluation of Different Histologic Reactions in Dentin-Pulp Organs after Stimulation with Laser, MTA, and TheraCal as Pulp Capping Therapies

Suzuki et al, ⁽⁴⁵⁾ stated that the use of a laser resulted in complete dentin bridge formation with the formation of newly odontoblast-like cells seen beneath the dentin bridge connected to the primary odontoblasts at both ends of the exposure.

The histological results of the TheraCal and Ca(OH) groups at 42 days' intervals in the exposure site showed the formation of partial and thin fibrous tissue at the exposure site while in some specimen's granulation tissue closing the exposure site, inflammatory cells infiltrate. This comes in agreement with Lee et al, (37) who suggested that TheraCal had low quality for the formation of calcific barriers, with widespread inflammation, and fewer promising odontoblastic layer configurations. This could be explained by the existence of free monomers with their known toxic effects which could be dispersed through the dentin to the underlying pulp tissues. While areas of calcification and edema were noticed in specimens treated with Ca(OH). These results agreed with de Albuquerque et al, (46) and Nakamura et al, (47) who observed distinctive liquefaction necrosis in the pulp tissues found close to the capping material in teeth treated with Ca(OH). However, they observed only small amounts of predentin onto the primary dentin walls underneath the necrotic layer.

Also, the histologic examination results in the current study at the mid-portion showed that the odontogenic zone in some specimens return to normal with its pseudostratified appearance with numerous blood capillaries and some specimens showed odontoblast-like cells. This result was confirmed by Suzuki et al, ⁽⁴⁵⁾ who stated that the pulpal morphology is a return to normal after the ending of the inflammation response.

CONCLUSIONS

The use of Laser, and MTA as pulp-capping therapies has a considerable positive histological reaction on the dentin-Pulp organs when compared with TheraCal and Ca(OH). MTA specimens form a complete dentine bridge after the end of the followup period. However, Laser specimens from incomplete dentine bridge after the end 42 days. The pulp tissue in both of MTA and Laser specimens returns to its normal structure by the end of follow-up periods. While the pulp specimens of TheraCal and Ca(OH) form granulation tissues after the end 42 days of follow-up period. TheraCal has a comparable result when compared with Ca(OH).

REFERENCES

- Li Z, Cao L, Fan M, Xu Q. Direct pulp capping with calcium hydroxide or mineral trioxide aggregate: A Metaanalysis. J Endod. 2015; 41:1412-7.
- Shah D, Lynd T, Ho D, Chen J, Vines J, Jung HD, et al. Pulp-dentin tissue healing response: A discussion of current biomedical approaches. J Clin Med. 2020; 9:434-43.
- Song M, Yu B, Kim S, Hayashi M, Smith C, Sohn S, et al. Clinical and molecular perspectives of reparative dentin formation: lessons learned from pulp-capping materials and the emerging roles of calcium. Dent Clin North Am. 2017; 61:93-110.
- Hanna SN, Perez Alfayate R, Prichard J. Vital pulp therapy an insight over the available literature and future expectations. Eur Endod J. 2020; 5:46-53.
- American Academy of Pediatric Dentistry. Pulp therapy for primary and immature permanent teeth. The Reference Manual of Pediatric Dentistry. Chicago, Ill.: American Academy of Pediatric Dentistry; 2021:399-407.
- 6. Ward J. Vital pulp therapy in cariously exposed permanent teeth and its limitations. Aust Endod J. 2002; 28:29-37.
- Yalcin M, Arslan U, Dundar A. Evaluation of antibacterial effects of pulp capping agents with direct contact test method. Eur J Dent. 2014; 8:95-99.
- Hilton TJ, Ferracane JL, Mancl L; Northwest Practicebased Research Collaborative in Evidence-based Dentistry (NWP). Comparison of CaOH with MTA for direct pulp capping: a PBRN randomized clinical trial. J Dent Res. 2013; 92:16S-22S.
- Akhlaghi N, Khademi A. Outcomes of vital pulp therapy in permanent teeth with different medicaments based on review of the literature. Dent Res J (Isfahan). 2015; 12:406-17.



- Alex G. Direct and indirect pulp capping: A brief history, material innovations, and clinical case report. Compend Contin Educ Dent. 2018; 39:182-89.
- Tomás-Catalá C, Collado-González M, García-Bernal D, Oñate-Sánchez RE, Forner L, Llena C, et al. Biocompatibility of new pulp-capping materials NeoMTA Plus, MTA repair HP, and Biodentine on human dental pulp stem cells. J Endodont. 2018;44. 126-32.
- Kaur M, Singh H, Dhillon JS, Batra M, Saini M. MTA versus Biodentine: Review of literature with a comparative analysis. J Clin Diagn Res. 2017;11: ZG01-ZG05.
- Bachoo IK, Seymour D, Brunton P. A biocompatible and bioactive replacement for dentine: Is this a reality? The properties and uses of a novel calcium-based cement. British Dent J. 2013; 214: 1-7.
- Cervino G, Laino L, D'Amico C, Russo D, Nucci L, Amoroso G, et al. Mineral trioxide aggregate applications in endodontics: A Review. Eur J Dent. 2020; 14:683-91.
- Arandi NZ, Rabi T. TheraCal LC: From biochemical and bioactive properties to clinical applications. Int J Dent. 2018; 2018:3484653.
- Abdullah H, Wassel M, Abd-Elaziz, A, Farid M. Evaluation of a light-cured calcium silicate (Theracal Lc) in primary molars pulpotomy after 12 months; A randomized controlled trial. Int J Clin Stud Med Case Rep. 2021; 8:1-6.
- Gandolfi MG, Siboni F, Prati C. Chemical-physical properties of TheraCal, a novel light-curable MTA-like material for pulp capping. Int Endod J. 2012; 45:571-9.
- Cannon M, Gerodias N, Viera A, Percinoto C, Jurado R. Primate pulpal healing after exposure and TheraCal application. J Clin Pediatr Dent. 2014; 38:333-7.
- Farivar S, Malekshahabi T, Shiari R. Biological effects of low level laser therapy. J Lasers Med Sci. 2014;5:58-62.
- Karoussis IK, Kyriakidou K, Psarros C, Koutsilieris M, Vrotsos JA. Effects and Action Mechanism of Low Level Laser Therapy (LLLT): Applications in Periodontology. Dentist. 2018; 8: 514-33.
- Rocha A, Vieira B, Andrade L, Monteiro A. Effects of low-level laser therapy on the progress of wound healing in humans: the contribution of in vitro and in vivo experimental studies. J Vasc Bras 2007; 6:258-66.
- Hedlund C, Stenotic N, Fossum T. small animal surgery. 2nd ed.2009; 727-730.2011; p 2:1097-105 and p727-730.
- 23. Kimyai S, Pournaghi-Azar F, Naser-Alavi F, Salari A. Effect of disinfecting the cavity with chlorhexidine on

the marginal gaps of Cl V giomer restorations. J Clin Exp Dent. 2017;9: e202-e206.

- Fahl N Jr. Direct-Indirect Class V Restorations: A Novel Approach for Treating Noncarious Cervical Lesions. J Esthet Restor Dent. 2015; 27:267-84.
- 25. Abo El-Mal EO, Abu-Seida AM, El Ashry SH. Biological evaluation of hesperidin for direct pulp capping in dogs' teeth. Int J Exp Pathol. 2021; 102:32-44.
- Güngörmüş M, Akyol U. The effect of gallium-aluminumarsenide 808-nm low-level laser therapy on healing of skin incisions made using a diode laser. Photomed Laser Surg. 2009; 27:895-99.
- Bakhtiar H, Nekoofar M, Aminishakib P, Abedi F, Naghi Moosavi F, Esnaashari E, et al. Human Pulp Responses to Partial Pulpotomy Treatment with TheraCal as Compared with Biodentine and ProRoot MTA: A Clinical Trial. J Endod. 2017; 43:1786-91.
- Scarano A, Manzon L, Di Giorgio R, Orsini G, Tripodi D, Piattelli A. Direct capping with four different materials in humans; histological analysis of odontoblast activity. J Endod 2003; 29:729-34.
- Ten Cate AN.: Structure of the oral tissues oral histology: development, structure and function. 8th Ed. The C. V. Mosby co. St. Louis. Missouri 2013; p1-13.
- About I. Recent Trends in Tricalcium Silicates for Vital Pulp Therapy. Curr Oral Health Rep 2018; 5:178–85.
- Holmstrom S. Veterinary dentistry for the technician and office staff. W.B. Saunders Company. Philadelphia 2000 p; 1-19.
- Sangwan P, Sangwan A, Duhan J, Rohilla A. Tertiary dentinogenesis with calcium hydroxide: a review of proposed mechanisms. Int Endod J 2013; 46:3-19.
- Cooper PR, Holder MJ, Smith AJ. Inflammation and regeneration in the dentin-pulp complex: a double-edged sword. J Endod 2014; 40: S46–51.
- Dammaschke T, Nowicka A, Lipski M, Ricucci D. Histological evaluation of hard tissue formation after direct pulp capping with a fast-setting mineral trioxide aggregate (RetroMTA) in humans. Clin Oral Investig 2019; 23: 4289–4299.
- Walsh L. Dental lasers: some basic principles. Postgrad Dent 1994; 4:26-9.
- D'Arcangelo C, Di Nardo-Di Maio F, Patrono C, Caputi S. NOS evaluations in human dental pulp-capping with MTA and calcium-hydroxide. Int J Immunopathol Pharmacol 2007; 20:27-32.

- 168
 37. Lee H, Shin Y, Kim S, Lee H, Choi H, Song J. Comparative Study of Pulpal Responses to Pulpotomy with ProRoot MTA, RetroMTA, and TheraCal in Dogs' Teeth. J Endod. 2015; 41:1317-24.
 - Pereira J, Bramante C, Berbert A, Mondelli J. Effect of calcium hydroxide in powder or in paste form on pulpcapping procedures: Histopathologic and radiographic analysis in dog's pulp. Oral Surg 1980; 50: 176-86.
 - Oguntebi B, Clark A, Wilson J. Pulp capping with Bioglass and autologus demineralized dentin in miniature swine. J Dent Res 1993; 72:484-9.
 - Chicarelli L, Webber M, Amorim J, Rangel A, Camilotti V, Sinhoreti M, et al. Effect of Tricalcium Silicate on Direct Pulp Capping: Experimental Study in Rats. Eur J Dent 2021; 15:101-108.
 - Parolia A, Kundabala M, Rao N, Acharya S, Agrawal P, Mohan M, et al. A comparative histological analysis of human pulp following direct pulp capping with Propolis, mineral trioxide aggregate and Dycal. Aust Dent J 2010; 55:59-64.
 - 42. Posten W, Wrone D, Dover J, Arndt K. Low-level laser

therapy for wound healing: mechanism and efficacy. Dermatol Surg 2005; 31:334-9.

- 43. Minatel D, Frade M, Franca S, Enwemeka C. Phototherapy promotes healing of chronic diabetic leg ulcers that failed to respond to other therapies. Lasers Surg Med 2009; 41:433-41.
- 44. Andrei M, Vacaru R, Coricovac A, Ilinca R, Didilescu A, Demetrescu I. The Effect of Calcium-Silicate Cements on Reparative Dentinogenesis Following Direct Pulp Capping on Animal Models. Molecules 2021; 6; 26:2725-34.
- 45. Suzuki M, Kato C, Kawashima S, Shinkai K. Clinical and histological study on direct pulp capping with CO₂ laser irradiation in human teeth. Oper Dent. 2019; 44:336-347.
- de Albuquerque D, Gominho L, Dos Santos R. Histologic evaluation of pulpotomy performed with ethylcyanoacrylate and calcium hydroxide. Braz Oral Res 2006; 20:226-30.
- Nakamura Y, Slaby I, Spahr A, Pezeshki G, Matsumoto K, Lyngstadaas S. Ameloblastin fusion protein enhances pulpal healing and dentin formation in porcine teeth. Calcif Tissue Int 2006; 78:278-84.

النشر الرسمي لكلية طب الأسنان جامعة الأزهر أسيوط مصر





AADJ, Vol. 5, No. 2, October (2022) - PP. 169

تقييم التفاعلات النسيجية المختلفة في أعضاء عجينة الأسنان بعد التحفيز باستخدام الليزر ، و ثالث اكسيد المعادن و سيليكات الكالسيوم المعدله كعلاجات لسد اللب

ايهاب حامد مصطفي الورداني1*, هاني عبدالحميد شريف2, محمد منير علي2, هاني محمود محمود2, علاء الدين عبدالله3

- 1. قسم بيولوجيا الفم والأسنان ,كلية طب الأسنان,جامعة الأزهر , أسيوط ، مصر
- 2. قسم بيولوجيا الفم والأسنان ، كلية طب الاسنان، جامعة الازهر,(القاهره ,بنين),مصر
- 3. قسم طب أسنان الأطفال وصحة الفم ، كلية طب الاسنان. جامعة الازهر,(القاهره ,بنين),مصر
 - * البريد الإلكترونىDREHAB.ELWARDANY @AZHAR.EDU.EG*

الملخص :

الهدف: تم إجراء هذه الدراسة النسيجية لتقييم التفاعلات النسيجية الختلفة في أعضاء لب العاج في لب كلاب الهجين بعد التحفيز باستخدام الليزر منخفض المستوى . ومركب ثلاثي أكسيد المعادن . و سيليكات الكالسيوم المعالج بالضوء. كعلاجات للتغطية ومقارنتها مع مادة الأسمنت التقليدية لهيدروكسيد الكالسيوم.

المواد والأساليب: تم اختيار ثمانية ذكور من الكلاب المهجنة تزن 10-15 كجم وتتراوح أعمارهم بين 12-18 شهرًا لهذه الدراسة. تم إجراء اختيار الحيوان وإدارته وبروتوكوله الجراحي وإعداده وفقًا للإجراءات الروتينية المعتمدة من قبل كلية الطب البيطري . جامعة القاهرة . مصر. أجريت جميع العمليات الجراحية تحت التخدير العام في غرفة عمليات معقمة تحت ظروف معقمة وعزل جزئي. تم تعريض اللب عن طريق تحضير قجويف من الدرجة الخامسة على السطح الشدقي للأسنان الضاحك. في كل كلب . تم تضمين أسنان الضاحك في أربع مجموعات مختلفة بناءً على إجراء العلاج (الجموعة 1: الليزر منخفض المستوي : الجموعة 2:ثالث أكسيد المعادن : الجموعة 3: سيليكات الكالسيوم المعدله : والجموعة 4 : ميدروكسيد الكالسيوم). كانت الفحوصات النسيجية تم إجراؤها باتباع الطرق التقليدية.تم تسجيل التفاعلات النسيجية في موقع التعرض والمنطقة الوسطى (بما في ذلك المناطق السنية. ولب اللب، وتكوين العاج الطرق التقليدية.تم تسجيل التفاعلات النسيجية في موقع التعرض

النتائج: أظهر الاكتشاف النسيجي تفاعلات نسيجية مختلفة في أعضاء عجينة الأسنان في موقع التعرض والمنطقة الوسطى استجابةً لمواد السد الختلفة في فترات متابعة مختلفة مع تأثير إيجابي أعلى باستخدام الليزر . ثم ثالث أكسيد المعادن متبوعًا بسيليكات الكالسيوم المعدله و هيدروكسيد الكالسيوم) في فترات متابعة مختلفة. ومع ذلك . أظهرت النتائج أن هذه التغيرات النسيجية أدت إلى تكوين جسر عاج متكلس جزئيًا أو كاملًا في علاجات الليزر و ثالث أوكسيد المعادن بعد 42 يومًا. وعاد اللب إلى حالته الطبيعية. بالإضافة إلى ذلك. أظهر سيليكات الكالسيوم المعدله و هيدروكسيد الكالسيوم) تكوين أنسجة حبيبية.

الخلاصة: إن استخدام الليزر و ثالث أكسيد المعادن كعلاجات لسد اللب له تفاعل نسيجي إيجابي كبير على أعضاء عجينة اللب عند مقارنته مع سيليكات الكالسيوم المعدله وهيدروكسيد الكالسيوم). تشكل عينات ثالث أكسيد المعادن جسر عاج كامل بعد نهاية فترة المتابعة. ومع ذلك. فإن عينات الليزر من جسر العاج غير المكتمل بعد 42 يومًا. سيليكات الكالسيوم المعدله له نتيجة ماثلة بالمقارنة مع هيدروكسيد الكالسيوم).

الكلمات المفتاحية: جهاز لب الأسنان ، التفاعلات النسيجية ، الليزر ، ثالث أكسيد المعادن ، سيليكات الكالسيوم المعدله